World Journal of Surgical Oncology



Case report

Open Access

Pancreatic metastasis of Merkel cell carcinoma and concomitant insulinoma: Case report and literature review

Jeannine Bachmann¹, Jorg Kleeff*¹, Frank Bergmann², Shailesh V Shrikhande¹, Wolfgang Hartschuh³, Markus W Büchler¹ and Helmut Friess¹

Address: ¹Department of General Surgery, University of Heidelberg, Heidelberg, Germany, ²Department of Pathology, University of Heidelberg, Heidelberg, Germany and ³Department of Dermatology, University of Heidelberg, Heidelberg, Germany

Email: Jeannine Bachmann - jeannine_bachmann@med.uni-heidelberg.de; Jorg Kleeff* - joerg_kleeff@med.uni-heidelberg.de; Frank Bergmann - frank_bergmann@med.uni-heidelberg.de; Shailesh V Shrikhande - shailesh_shrikhande@med.uni-heidelberg.de; Wolfgang Hartschuh - wolfgang_hartschuh@med.uni-heidelberg.de; Markus W Büchler - markus_buechler@med.uni-heidelberg.de; Helmut Friess - helmut_friess@med.uni-heidelberg.de

* Corresponding author

Published: 01 September 2005

World Journal of Surgical Oncology 2005, **3**:58 doi:10.1186/1477-7819-3-58

Received: 19 May 2005 Accepted: 01 September 2005

This article is available from: http://www.wjso.com/content/3/1/58

© 2005 Bachmann et al; licensee BioMed Central Ltd.

This is an Open Access article distributed under the terms of the Creative Commons Attribution License (http://creativecommons.org/licenses/by/2.0), which permits unrestricted use, distribution, and reproduction in any medium, provided the original work is properly cited.

Abstract

Background: Merkel cell carcinomas are rare neoplasm of neuroendocrine origin, usually observed in elderly people in areas with abundant sunlight, and predominantly located on the head and neck, extremities, and trunk. In many patients, a local recurrence after resection of the primary tumour and even distant metastases can be found.

Case presentation: We report an unusual occurrence of pancreatic metastases from a previously diagnosed Merkel cell carcinoma with the discovery of a concomitant insulinoma. An 82-year old lady suffered from recurrent attacks of hypoglycemia and presented with an abdominal mass, 2 years prior she had an excision done on her eyebrow that was reported as Merkel cell carcinoma. An extended distal pancreatectomy and splenectomy along with resection of the left flexure of the colon for her abdominal mass was carried out. Final histopathology of the mass was a poorly differentiated endocrine carcinoma in the pancreatic tail, in the peripancreatic tissue and in the surrounding soft tissue consistent with metastatic Merkel cell carcinoma in addition to an insulinoma of the pancreatic body.

Conclusion: This is the first documented case of a metastatic Merkel cell carcinoma and a concomitant insulinoma, suggesting either a mere coincidence or an unknown neuroendocrine tumor syndrome.

Background

Merkel cell carcinoma is a rare cutaneous neoplasm of neuroendocrine origin, usually observed in elderly people in areas with abundant sunlight. Affected skin areas are predominantly the head and neck, but the extremities and trunk are other predisposed areas [1-4]. In a review of 1024 patients, the primary tumour was found on the head and neck in 40% of the patients, in 33% on the

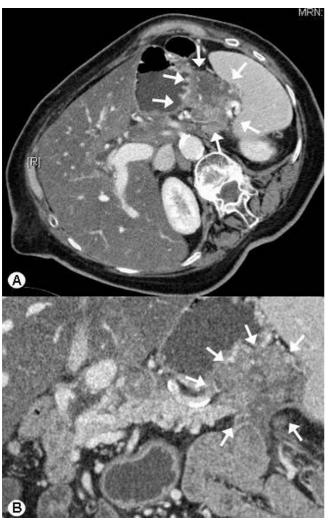

Figure 1
Computed tomography scan of the abdomen revealed a large lesion of 5 to 6 cm in relation to the pancreatic body and tail (venous phase A, B, arrows).

extremities and in 23% on the trunk [5]. In 98% of reported cases this cancer could be found in Caucasians, suggesting possible protection by darker skin pigmentation [5]. While the exact incidence remains unknown, Hodgson found an increase in the incidence of Merkel cell carcinoma from 0.15 cases per 100,000 in 1986 to around 0.44 cases per 100,000 in 2001; the highest incidence of 4.28 per 100,000 was found in patients over 85 years [6]. The literature review of 1024 patients showed a mean age of 69 years at diagnosis [5]. We report an unusual occurrence of pancreatic metastases from a previously diagnosed Merkel cell carcinoma with the discovery of a concomitant insulinoma.

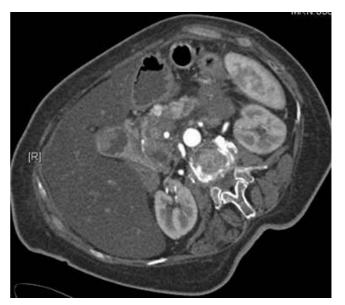

Figure 2
Arterial phase of the computed tomography scan of the abdomen shows a hypervascularized area (arrows) in the pancreatic body.

Case presentation

A 82-year old lady presented to the Department of General Surgery at the University of Heidelberg, Germany with recurrent attacks of hypoglycemia and a large abdominal mass. While diagnostic tests repeatedly documented glucose levels below 40 mg/dl (normal levels 80 - 120 mg/dl), a computed tomography (CT) (Figure 1A, B) scan of the abdomen revealed a large lesion of around 5 to 6 cm in relation to the pancreatic body and tail. There were also large masses of about 3-5 cm in the retroperitoneum and in the area of the celiac trunk and around the mesenteric artery. Furthermore, in the pancreatic body there was a hypervascularized area (Figure 2), that was suspicious for an insulinoma. Clinically this lady, who was not thriving, reported a weight loss of 12 kilograms over the previous 4 months. A somatostatin receptor scintigraphy showed an enhanced uptake in the region of the pancreatic body/tail as well as in the right axilla (a palpable mass was also noted there) and excluded the possibility of other involved areas.

She gave a past history of an operation done on the right eyebrow 2 years prior for a 0.8×0.8 cm lesion (Figure 3) that was reported as a Merkel cell carcinoma. Histopathology showed rather uniform tumor cells in a trabecular growth pattern (Figure 4a) with monomorphous palestained nuclei and many mitoses (Figure 4b). There was invasion of dermal lymphatics and blood vessels (Figure

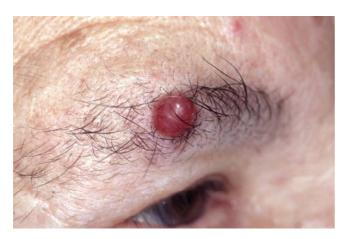

Figure 3
Merkel cell carcinoma on the right eyebrow.

4a, c, insert). Immunohistochemistry revealed strong positivity for cytokeratin 20 (Figure 4c) and neurofilament (not shown) in the characteristic dot-like pattern and a weak expression of chromogranin A (Figure 4d). After excision, radiation therapy was also administered only at the site of the primary lesion, the draining lymphatic vessels and the first lymph node station. A year later, a large abdominal mass was noted of uncertain origin and an ultrasound guided biopsy showed an unspecified small cell cancer. In view of the large mass with additional suspicious areas being noted in the spleen, left adrenal gland and axilla, she had been subjected to palliative radiotherapy of 30 Gray over 2 months. However no definitive diagnosis of metastasis in these areas was established. With a working clinical diagnosis of symptomatic insulinoma not responding to medical measures, a decision for surgical resection of this large lesion was inevitable, the age of the patient and the previous history of palliative radiation just 6 months prior notwithstanding.

Operative details

Surgical exploration revealed a large mass of about 5 cm in the tail of the pancreas, in close proximity to the spleen and the splenic flexure of the transverse colon. However there was no evidence of any metastatic disease to the liver, peritoneum and the adnexae. After a careful and meticulous mobilization, a distal pancreatectomy, splenectomy, and adrenalectomy along with resection of the splenic flexure of the colon were performed.

Pathological examination revealed a tumor with manifestations in the pancreatic tail, the adrenal gland, the peripancreatic tissue, and the surrounding soft tissue. Grossly, the mass displayed a whitish and glassy cut surface, con-

taining extended areas of haemorrhage and necrosis. Histologically, the tumor displayed endocrine architecture with mostly solid formations of rather monomorphic cells. The tumor was mitotically highly active (mitotic count >10 per high power field) and contained abundant areas of necrosis. Immunohistochemically, the tumor cells were strongly positive for the endocrine marker synaptophysin and for cytokeratin 20 while there was no expression of insulin. The proliferative activity (MIB-1) reached approximately 80% (Figure 5).

Furthermore, gross examination of the resected specimen revealed a well demarcated, brownish tumor of the pancreatic body, measuring 1.2 cm in diameter. This tumor microscopically displayed endocrine architecture with trabecular arrangements of uniform tumor cells, showing no mitotic activity. Immunohistochemistry revealed strong positivity for synaptophysin as well as focal positivity for insulin. The proliferative activity (MIB-1) was approximately 1% (Figure 6). The diagnosis of a poorly differentiated endocrine carcinoma (Merkel cell carcinoma) along with that of benign pancreatic insulinoma was thus made.

The patient had a smooth postoperative recovery, the bouts of hypoglycaemia completely disappeared, and she was discharged home within 3 weeks of surgery. She is presently asymptomatic and remains on regular follow up.

Discussion

Though a very rare tumor, Merkel cell carcinoma is inherently aggressive. The cells of origin are thought to be Merkel cells, which are neuroendocrine cells present in the basal layer of the epidermis. However the exact origin is controversial since often on immunohistological examination both epidermal and neuroendocrine features can be found. This tumor has a high tendency for local recurrence [2,7-9]. While in up to 50% of patients local recurrence after excision is observed, most are diagnosed within two years of the primary resection [1]. 50 - 75% of the patients develop lymph node metastases [5,9-12]. Distant metastases are described in many cases [1,5,7,8,13]. The survival depends on the treatment and the stage at diagnosis. In a study of 251 patients, the 5-year survival rate was 97% for those who had no positive lymph nodes on histological examination. In contrast the 5-year survival was 52% in those who presented with positive lymph nodes [1]. Shalhub et al, reported on a case of metastatic Merkel cell cancer. In their case the patient showed a lymph node in the axilla and in the groin. At the same time a CT scan showed multiple enlarged portocaval and gastrohepatic lymph nodes as well as a small lesions in the vicinity of the colon, which were metastatic Merkel cell carcinoma on histological examination [13].

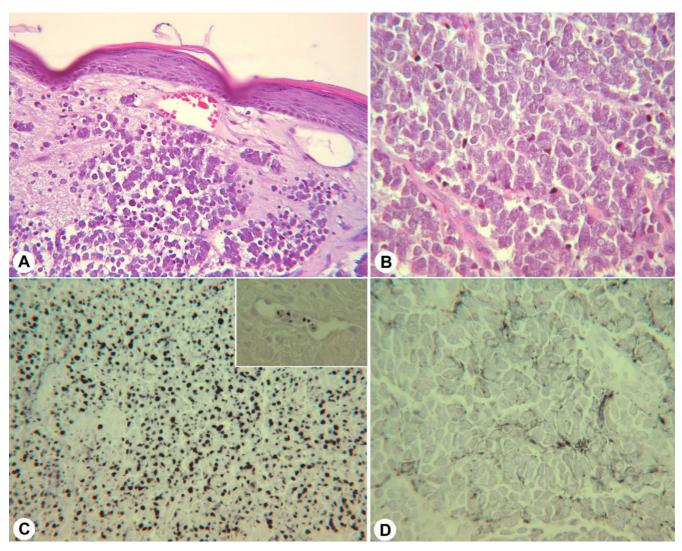

Figure 4

Merkel cell carcinoma – primary tumor. A, B: Hematoxylin and eosin staining. A. Lower magnification showing intravasal tumor cells. B: Monomorphous tumor cells, pale staining nuclei, many mitotic figures. C: Strong cytokeratin 20 staining. Insert: Intravasal cytokeratin 20-positive tumor cells. D: Weak chromogranin A staining

Aggressive therapy of the primary tumor is crucial for improved outcomes. Surgery and adjuvant radiotherapy provide good local control of the primary tumor [5]. A retrospective study of 35 patients suffering from Merkel cell carcinoma showed that wide excision, lymph node dissection and adjuvant radiotherapy decreased the locoregional recurrence, and patients had a better survival [14]. In a review of 1024 patients, the recurrence rate was 10.5% in those who received radiotherapy in comparison to 52.6% without radiation following resection [5].

Pancreatic Metastases from Merkel Cell Cancer

The majority of the neoplasms in the pancreas have their origin in the organ itself. In a study examining 973 surgical specimen, only 38 metastatic tumors to the pancreas were noted [15]. The origin of pancreatic metastases were lymphomas, carcinomas of stomach, kidney, lung and others, as well as a Merkel cell carcinoma [15]. A Medline search with the key words Merkel cell cancer, Merkel cell carcinoma, metastatic disease, pancreatic metastases and surgical treatment revealed two additional reports of pancreatic metastasis from a Merkel cell carcinoma: One patient had a 4 cm violaceous firm subcutaneous nodule of the left

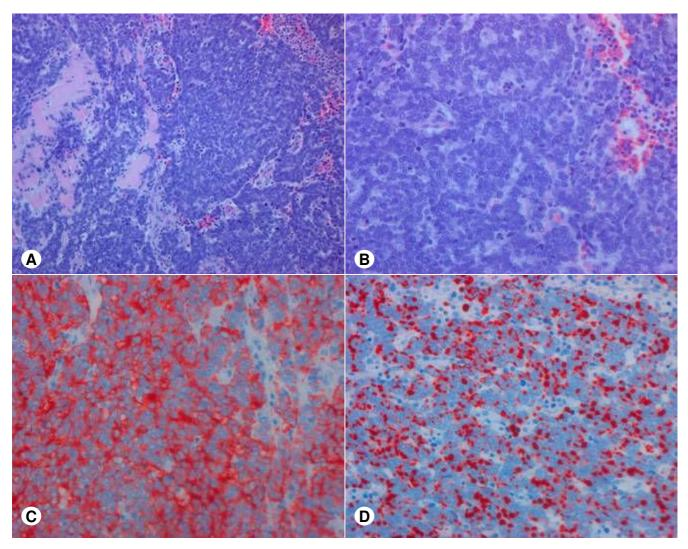

Figure 5
Merkel cell carcinoma metastasis in the pancreas. A, B: Hematoxylin and Eosin staining. C: Synaptophysin staining. D: Cytokeratin 20 staining.

lower eyelid. The remaining findings on physical examination were unremarkable. A biopsy confirmed that as Merkel cell tumor. Later this patient presented with jaundice and a cystic lesion (approximately 5 cm in diameter) in the pancreas. Subsequent laparoscopy showed evidence of peritoneal carcinomatosis, which was histological confirmed as a metastasis of the primary Merkel carcinoma [7]. In another case report, a 64-year old man presented with a short history of jaundice. A CT scan of the abdomen showed a large 6 cm mass in the head of the pancreas. Histological examination revealed a metastasis of Merkel cell carcinoma approximately two years after resection of a Merkel cell carcinoma resected from his finger [8]. As regards the role of imaging in Merkel cell car-

cinoma, clinical information is still insufficient to fully appreciate the role of imaging in the management of this condition. A better imaging algorithm is expected with increased awareness and improved clinical understanding of this uncommon neoplasm. Currently, CT scan, along with magnetic resonance imaging, appears to be imaging modality of choice. Contrast enhanced computed tomography (CT) demonstrates high-attenuation adenopathy and soft-tissue nodules. Solid abdominal organs targeted by metastasis manifest as hypervascular lesions with ring-like enhancement [16,17].

Our case adds some more information to the existing pool of knowledge about this tumor. It is well documented that

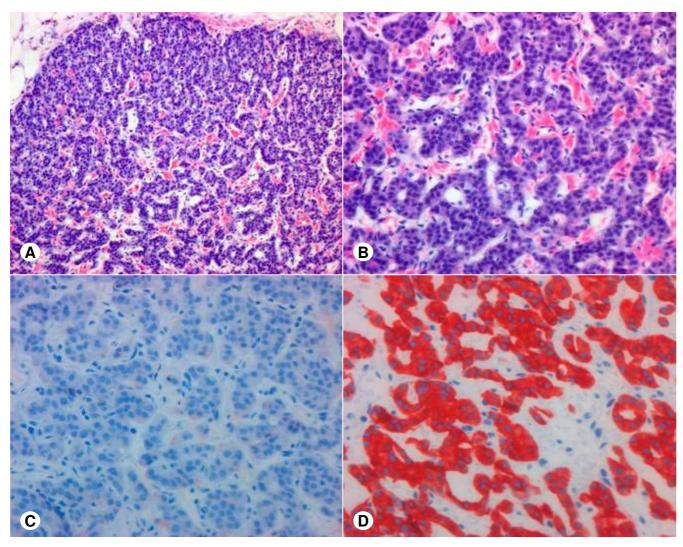

Figure 6 Insulinoma in the pancreatic body. A, B: Hematoxylin and Eosin staining. C: Insulin staining (note the focal positivity). D: Synaptophysin staining.

treatment principles of this rare tumor revolve around adequate surgical resection and the addition of radiotherapy [2,18]. In systemic disease, many combinations of chemotherapeutic agents have been used with poor results [19]; although in a recent study, Merkel cell carcinoma was chemosensitive but rarely chemocurable in patients with metastases or locally advanced tumors [20]. While this elderly lady was possibly subjected to palliative radiotherapy given the extent of her abdominal mass, her unrelenting symptoms and the fact that age over 60 years is a poor prognostic factor in Merkel cell carcinoma prompted us to consider a surgical resection in spite of her advanced age. However, the symptoms (severe hypoglycemia) were not related to the metastatic Merkel cell carci-

noma, but to the concomitant insulinoma. While her symptoms completely resolved due to excision of the insulinoma, the R0 excision of the Merkel cell carcinoma could also be expected to provide survival benefit; however this remains to be seen on longer follow-up.

Interestingly, Fincher *et al* reported a Merkel cell carcinoma with a concomitant somatostatinoma. Our case is the second case of Merkel cell carcinoma with a concomitant endocrine tumor. As already speculated by Fincher *et al*, this "occurrence may represent a previously undescribed neuroendocrine tumor syndrome, and this possibility should be considered when either tumor is diagnosed" [21]. Modern molecular biological methods

may help to elucidate whether common molecular alterations are present in these tumor types.

Competing interests

The author(s) declare that they have no competing interests.

Authors' contributions

JB collated the information, searched the literature and wrote the manuscript.

FB and **WH** contributed to the pathological aspects of the manuscript and helped in preparing the manuscript.

JK and SVS assisted in literature search and writing of the manuscript.

MWB and HF managed the patient and helped in preparing the manuscript and edited the final version with JK.

All authors read and approved the final version of the manuscript.

Acknowledgements

Written consent was obtained from the patient for publication of this case.

References

- Allen PJ, Bowne WB, Jaques DP, Brennan MF, Busam K, Coit DG: Merkel cell carcinoma: prognosis and treatment of patients from a single institution. J Clin Oncol 2005, 23:2300-2309.
- Eng TY, Boersma MG, Fuller CD, Cavanaugh SX, Valenzuela F, Herman TS: Treatment of merkel cell carcinoma. Am J Clin Oncol 2004, 27:510-515.
- Ferringer T, Rogers HC, Metcalf JS: Merkel cell carcinoma in situ. | Cutan Pathol 2005, 32:162-165.
- Haag ML, Glass LF, Fenske NA: Merkel cell carcinoma. Diagnosis and treatment. Dermatol Surg 1995, 21:669-683.
- Medina-Franco H, Urist MM, Fiveash J, Heslin MJ, Bland KI, Beenken SW: Multimodality treatment of Merkel cell carcinoma: case series and literature review of 1024 cases. Ann Surg Oncol 2001, 8:204-208
- Hodgson NC: Merkel cell carcinoma: changing incidence trends. J Surg Oncol 2005, 89:1-4.
- Bachmeyer C, Alovor G, Chatelain D, Khuoy L, Turc Y, Danon O, Laurette F, Cazier A, N'Guyen V: Cystic metastasis of the pancreas indicating relapse of Merkel cell carcinoma. Pancreas 2002, 24:103-105.
- Ouellette JR, Woodyard L, Toth L, Termuhlen PM: Merkel cell carcinoma metastatic to the head of the pancreas. JOP 2004, 5:92-96.
- Rufini V, Perotti G, Brunetti M, Crescenzi A, Fadda G, Troncone L: Unsuspected testicular metastases from Merkel cell carcinoma: a case report with therapeutic implications. Am J Clin Oncol 2004, 27:636-637.
- Pitale M, Sessions RB, Husain S: An analysis of prognostic factors in cutaneous neuroendocrine carcinoma. Laryngoscope 1992, 102:244-249.
- Queirolo P, Gipponi M, Peressini A, Disomma CF, Vecchio S, Raposio E, Guenzi M, Sertoli MR, Cafiero E: Merkel cell carcinoma of the skin. Treatment of primary, recurrent, and metastatic disease: review of clinical cases. Anticancer Res 1997, 17:673-677.
- Westgate SJ: Radiation therapy for skin tumors. Otolaryngol Clin North Am 1993, 26:295-309.
- Shalhub S, Clarke L, Morgan MB: Metastatic Merkel cell carcinoma masquerading as colon cancer. Gastrointest Endosc 2004, 60:856-858.

- Kokoska ER, Kokoska MS, Collins BT, Stapleton DR, Wade TP: Early aggressive treatment for Merkel cell carcinoma improves outcome. Am J Surg 1997, 174:688-693.
- Adsay NV, Andea A, Basturk O, Kilinc N, Nassar H, Cheng JD: Secondary tumors of the pancreas: an analysis of a surgical and autopsy database and review of the literature. Virchows Arch 2004, 444:527-535.
- Gollub MJ, Gruen DR, Dershaw DD: Merkel cell carcinoma: CT findings in 12 patients. AJR Am J Roentgenol 1996, 167:617-620.
- Nguyen BD, McCullough AE: Imaging of Merkel cell carcinoma. Radiographics 2002, 22:367-376.
- Eng TY, Naguib M, Fuller CD, Jones WEIII, Herman TS: Treatment of recurrent Merkel cell carcinoma: an analysis of 46 cases. Am J Clin Oncol 2004, 27:576-583.
- Ratner D, Nelson BR, Brown MD, Johnson TM: Merkel cell carcinoma. J Am Acad Dermatol 1993, 29:143-156.
- Voog E, Biron P, Martin JP, Blay JY: Chemotherapy for patients with locally advanced or metastatic Merkel cell carcinoma. Cancer 1999, 85:2589-2595.
- Fincher RK, Christensen ED, Tsuchida AM: Ampullary somatostatinoma in a patient with Merkel cell carcinoma. Am J Gastroenterol 1999, 94:1955-1957.

Publish with **Bio Med Central** and every scientist can read your work free of charge

"BioMed Central will be the most significant development for disseminating the results of biomedical research in our lifetime."

Sir Paul Nurse, Cancer Research UK

Your research papers will be:

- available free of charge to the entire biomedical community
- peer reviewed and published immediately upon acceptance
- cited in PubMed and archived on PubMed Central
- yours you keep the copyright

Submit your manuscript here: http://www.biomedcentral.com/info/publishing_adv.asp

